# **CASE REPORT**

**Open Access** 

# Misdiagnosis of vasitis: a potential diagnostic pitfall with computed tomography



Yi Hong Li<sup>1\*</sup>, Zhon min Huang<sup>1</sup>, Ji kuen Yu<sup>2</sup>, Yi Sheng Lin<sup>1</sup>, Chao Yu Hsu<sup>1</sup> and Min Che Tung<sup>1</sup>

# Abstract

**Background:** Vasitis is a rare condition that may be challenging for the clinical practitioner. Sometimes it is misdiagnosed as incarcerated inguinal hernia; thus, patients end up receiving unnecessary surgery. Compared with the traditional approach with only sonography, the more recent introduction of computed tomography in the diagnostic process has provided higher quality imaging and more detailed anatomy. Consequently, some urologists advocate the efficacy of computed tomography in the differential diagnosis of difficult cases.

**Case presentation:** We present the case of a 23-year-old male who suffered from right inguinal pain and swelling. His scrotum ultrasound showed multiple tubular structure dilatation within the subinguinal area and no testis torsion. The initial diagnosis was a right inguinal hernia. Computed tomography supported that initial diagnosis, and we presumed the lesion represented a herniation of the omentum with mesenteric vessels. Since there was a suspicion of hernia incarceration, the patient underwent diagnostic laparoscopy, which did not reveal herniation, but only erythematous reaction and swelling over the right spermatic cord. Following a final diagnosis of vasitis, he received empirical antibiotic treatment and his symptoms entirely resolved.

**Conclusions:** Even though computed tomography can provide thorough imaging of the urogenital system, the contrast enhancement within vessels and inflammatory organs can still be misleading in the diagnostic process.

Keywords: Vasitis, Incarcerated inguinal hernia, Computed tomography, Diagnostic laparoscopy

\*Correspondence: saltmanlight@gmail.com

<sup>1</sup> Division of Urology, Department of Surgery, Tungs'Taichung MetroHarbor Hospital, No.699, Section 8, Taiwan Boulevard, Wuqi District, Taichung City 43503, Taiwan

Full list of author information is available at the end of the article



© The Author(s) 2022. **Open Access** This article is licensed under a Creative Commons Attribution 4.0 International License, which permits use, sharing, adaptation, distribution and reproduction in any medium or format, as long as you give appropriate credit to the original author(s) and the source, provide a link to the Creative Commons licence, and indicate if changes were made. The images or other third party material in this article are included in the article's Creative Commons licence, unless indicated otherwise in a credit line to the material. If material is not included in the article's Creative Commons licence and your intended use is not permitted by statutory regulation or exceeds the permitted use, you will need to obtain permission directly from the copyright holder. To view a copy of this licence, visit http://creativecommons.gr/jublicdomain/zero/1.0/) applies to the data made available in this article, unless otherwise stated in a credit line to the data.

# Résumé

**Contexte:** La déférendite est. une maladie rare qui peut présenter des difficultés pour le praticien. Parfois, elle est. diagnostiquée à tort comme une hernie inguinale incarcérée; ce qui amène les patients à subir une intervention chirurgicale inutile. Par rapport à l'approche traditionnelle avec la seule échographie, l'introduction plus récente de la tomodensitométrie dans le processus diagnostique a fourni une imagerie de meilleure qualité et une anatomie plus détaillée. Par conséquent, certains urologues préconisent l'efficacité de la tomodensitométrie dans le diagnostic différentiel des cas difficiles.

**Présentation du cas:** Nous rapportons le cas d'un homme de 23 ans qui souffrait d'une douleur et d'une tuméfaction inguinales droites. L'échographie du scrotum a montré une dilatation de multiples structures tubulaires dans la région subinguinale, sans torsion du testicule. Le diagnostic initial a été une hernie inguinale droite. La tomodensitométrie a confirmé ce diagnostic initial, et nous avons supposé que la lésion représentait une hernie de l'épiploon avec des vaisseaux mésentériques. Comme il y avait une suspicion d'incarcération de hernie, le patient a subi une laparoscopie diagnostique, qui n'a pas révélé de hernie, mais seulement une réaction érythémateuse et un gonflement du cordon spermatique droit. Après un diagnostic final de déférendite, le patient a reçu un traitement antibiotique empirique et ses symptômes ont été entièrement résolus.

**Conclusions:** Même si la tomodensitométrie peut fournir une imagerie approfondie du système urogénital, l'amélioration du contraste dans les vaisseaux et les organes inflammatoires peut encore être trompeuse dans le processus diagnostique.

Mots-clés: Déférenditehernie inguinale incarcéréetomodensitométrielaparoscopie diagnostique

# Background

Vasitis is an infection or inflammatory condition of the vas deferens [1]. Vasitis nodosa refers to a chronic type of infection of the vas deferens with mild to asymptomatic disease [2]. Acute vasitis is a benign disease, and most patients only require antibiotic treatment. However, it is challenging for clinicians to differentiate it from incarcerated inguinal hernia [3]. The two diseases share similar characteristics, such as the acute onset, palpable lump within or below the inguinal area, and tenderness. Previously, sonography was used for diagnosis, but its sensitivity and specificity were not clarified. Some studies have suggested that a computed tomography (CT) scan should be used for a definitive diagnosis whenever the sonography report is equivocal [4]. However, fat stranding between the spermatic cords can mimic an incarcerated bowel loop on a CT scan, making it difficult to obtain a correct diagnosis.

# **Case presentation**

A 23-year-old man presented rapidly worsening subacute pain and swelling in the right inguinal area. This had lasted for 4 days before admission. There was no history of dysuria, nausea, vomiting, or bowel habit change, and his visual analogue scale (VAS) pain score remained below 4. Moreover, the patient denied any history of systemic disease or previous surgery. His history was also negative regarding weight-bearing, chronic cough, trauma, or strenuous exercises before symptoms onset. Notably, the patient had no family history of testicular torsion. Physical examination showed right subinguinal erythema and tenderness. However, Prehn's sign was negative, and there was no swelling of the testis and epididymis bilaterally (Fig. 1A). Inguinal hernia, infectious diseases such as orchitis or epididymitis, and an atypical presentation of testicular torsion were considered as possible differential diagnoses. A scrotal Doppler echography was performed, which revealed intact bilateral testicular blood flow and homogeneous testicular content (Fig. 2A & B). Mild hydrocele was noted. However, an indeterminate hypoechoic lesion was shown above the right epididymis, with multiple tubular structures and reactive fluid accumulation (Fig. 2C & D). The diameter was not greater than 2mm. Valsalva manoeuvre during the ultrasound could not be performed due to the poor cooperation of the patient. A right inguinal hernia was suspected, and incarceration was not ruled out. Laboratory studies showed increased white blood cell count  $(1.2 \times 10^3/\mu L)$ ; reference range,  $4-10 \times 10^3/\mu L$ ) and elevated C-reactive protein levels (CRP; 3.21 mg/ dL; reference normal range, <0.3 mg/dL); however, betahuman chorionic gonadotropin (beta-HCG; reference normal range < 0.16 ng/mL) and alpha-fetoprotein (AFP; reference normal range < 8.78 ng/mL) levels were within the normal limits. Urine analysis revealed microscopic hematuria without pyuria. CT showed a segmental ileal loop within the right inguinal area and multiple hyperdense tubular organs incarcerated into the right scrotum (Fig. 3). Accordingly, omental incarceration was suspected, and diagnostic laparoscopy was performed. During the operation, we noted bilateral intact internal rings, while swelling and erythematous reaction over

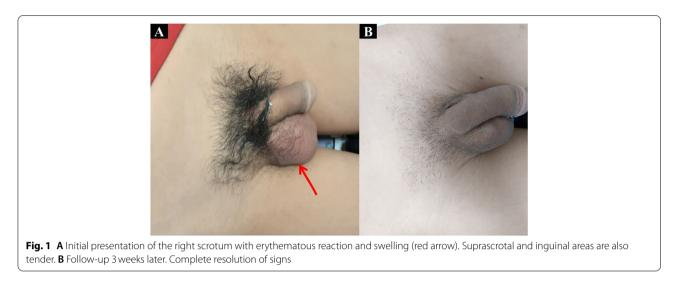

the right spermatic cord were noted, along with greater omentum adhesions (Fig. 4). Postoperatively, the patient had only one episode of fever, which reached 38.2 °C. Consequently, the diagnosis was made of vasitis. Initially, he was treated with ceftriaxone as empirical antibiotic treatment, then switched to cefazolin plus gentamicin on postoperative day 3. The patient was discharged on postoperative day 5, with the prescription to continue the antibiotic treatment (cephalexin) for seven more days. At subsequent follow-up visits, he denied any discomfort. No erythema, swelling, or tenderness was found during physical examination (Fig. 1B).

# Discussion

Vasitis can be classified as either an acute infection/ inflammation or a chronic disease. The chronic condition, also known as vasitis nodosa, was first described in 1943 by Benjamin [1]. The histopathological examination

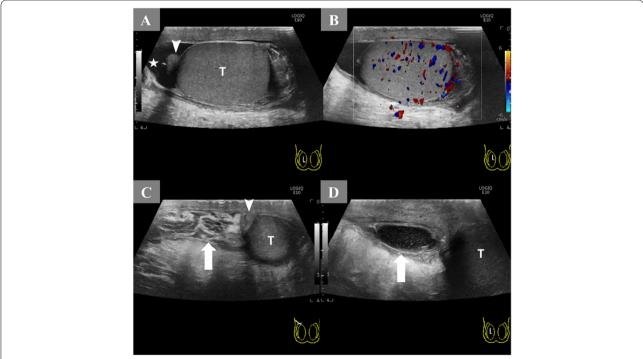

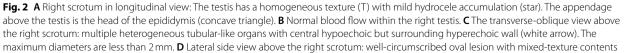

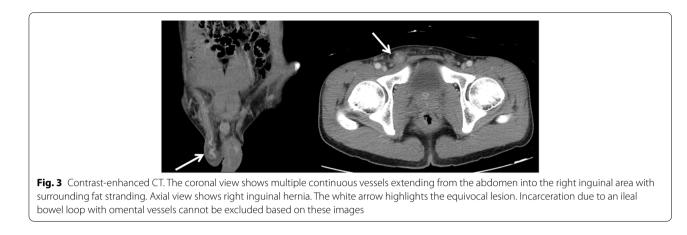

may reveal a narrow vasal wall, thickened muscular coat, and evidence of inflammation over the surrounding tissue, such as fibrosis and lymphocyte infiltration [2]. Vasitis is a benign disease that can be either asymptomatic or present as a protruding mass with focal tenderness over the inguinal area. It is usually self-limiting and resolves spontaneously.

The pathophysiology is associated with obstruction or injury to the vas deferens, which is a complication of vasectomies. Indeed, post-vasectomy pain syndrome is associated with chronic vasitis [5]. In a retrospective study of 11 patients, Clavijo et al. [6] demonstrated other risk factors for vasitis, such as prior herniorrhaphy, prostatectomy, and possible HIV infection. However, for patients with no such history, vasitis could go underdiagnosed because it mimics other diseases.

Infectious vasitis is associated with retrograde spread from cystitis, epididymitis, or prostatitis. Possible pathogens include *Escherichia coli* and *Haemophilus influenzae* [7]. Sexually-transmitted infections [4] and infections due to *Chlamydia trachomatis* [8] have also been reported. Rare pathogens such as *Mycobacterium tuberculosis* and Brucella have also been isolated [9]. Even though the urine culture is usually negative, we suggest routine urinalysis and culture before antibiotic treatment since concurrent urinary tract or surrounding organ infection may be present. The choice of initial empirical antibiotics can be based on sexual history, with consequent prescription of azithromycin or doxycycline for those with a history of recent sexual activities and quinolone for all others.

Sonography was the gold standard for diagnosis before the widespread use of high-resolution CT images. Yang et al. [10] reported retrospective sonographic findings in 12 patients with acute vasitis. Ten patients had lesions in the scrotum, one in the suprascrotal area, and one in both. Only one patient had undergone a vasectomy. A dilated vas deferens could be observed on a longitudinal greyscale sonography view. Heterogeneously hypoechoic lesions could be found within the scrotum under a transverse view. All patients showed increased blood flow on colour Doppler. Concomitant findings of epididymitis (11/12) and hydrocele (8/12) were also reported.

Some differential diagnoses should be considered before a definitive diagnosis of vasitis is made. First, an incarcerated inguinal hernia can present similar features in the acute setting. However, diameters of dilated bowel loops can be significant great in an inguinal hernia, with

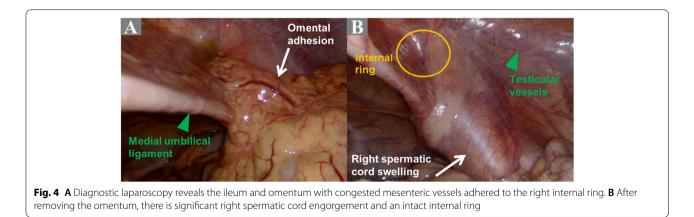

or without bowel gas (hyperechoic spots) [11]. A Valsalva manoeuvre performed during the ultrasound helps differentiate hernia from varicoceles. A multiple dilated pampiniform plexus of spermatic veins can be found as varicoceles, with a diameter greater than 3mm, along with venous reflux during the Valsalva manoeuvre [12]. Varicoceles usually present on the left side, owing to the nutcracker effect on the left renal vein being compressed by the aorta and superior mesenteric artery. In addition, abscesses, benign and malignant tumours over the spermatic cord or the epididymis may be confused with vasitis under ultrasound [13, 14].

Although the diagnosis of vasitis entails differential diagnosis with a wide range of other clinical conditions, clinicians usually focus on ruling out only the acute ones, such as incarcerated inguinal hernia and testicular torsion. The initial diagnostic approach is with ultrasound. However, some studies revealed equivocal ultrasound results, thus advocating the use of further imaging modalities. Lin et al. [15] reported a case of vasitis with negative sonographic findings. Eddy et al. [16] and Kerkeni et al. [3] reported that three patients were initially misdiagnosed to have incarcerated inguinal hernias. Normal and symmetric testicular and epididymal sizes and blood flow were reported using sonography. Patel et al. [9] used magnetic resonance imaging (MRI) for diagnosis. Further imaging modalities are warranted and can be used if the ultrasound report is equivocal or does not correlate with the clinical findings. A contrast CT scan is valuable and can provide detailed information on the anatomy of each case; thus, an incarcerated inguinal hernia can easily be identified by this technique.

Unfortunately, few published papers have reported on the diagnosis of vasitis using CT scans since the previous approach to diagnosis was based only on ultrasound assessment. In a typical CT scan of vasitis [3, 4, 15-18], edematous changes over the spermatic cord and surrounding fat stranding are usually observed. Since contrast enhancement is dependent on the density of vessels, CT scans of inguinal hernias tend to enhance the bowel wall (peripheral predominance). In contrast, in vasitis, it tends to enhance the surrounding spermatic cord (central predominance) with peripheral inflammation. However, it is not exactly that the phase of contrast enhancement may be different from every intuition's protocol, and the disease stage may affect the contrast distribution. As the thickened spermatic cord could mimic a bowel loop, the coronal view allows for establishing the correct diagnosis. Bowel loops have fluid or gas content, and the bowel wall is often dilated due to the proportional obstruction level. For vasitis, there is remarkable contrast enhancement on the spermatic cord, and thinner structures than bowel loops are displayed, with comparatively inferior and consistent diameters. In addition, there should be no traceable bowel loop herniation in the inguinal canal. Nevertheless, some other rare cases remain that may mimic the findings without bowel loops herniation on CT scan: 1. Amyand's hernia due to an incarcerated appendix into the inguinal canal [19] 2. Inguinal herniation of mesenteric fat [20], hematoma [21] or cysts [22]. Compared with the equivocal findings that CT scans may vield in such instances, MRI has higher values on soft tissues so that the tract of the vas deferens can be clearly traced from the seminal vesicle. Vas deferens presents low intensity on both T1 and T2-weighted scans, while in vasitis, the edematous tissue can be adequately differentiated from the surrounding tissue. MRI also holds the advantage of no exposure to ionising radiation, especially in adolescents, who are the most prone to having vasitis. Even if characterised by many advantages, MRI is unfortunately still not readily applicable in the acute setting.

Compared with the typical clinical picture of vasitis reported in previous studies, our patient had enlargement and hyperattenuation over the spermatic cord and its adjacent vessels, with peripheral fat stranding on a CT scan. There was no intratubular content. The tubular structure could be traced back to the small bowel without interruption. Thus, the patient was misdiagnosed with omental or mesenteric incarceration in the inguinal area. That was the reason why we resolved to perform a diagnostic laparoscopy.

# Conclusions

To the best of our knowledge, this is the first case report of a patient with vasitis with a detailed medical record from physical examination to the definitive diagnosis through laparoscopy. Since vasitis is a rare disease, first and foremost, it is essential to differentiate it from acute severe conditions, such as testicular torsion and incarcerated inguinal hernia. Contrary to testicular torsion, there has been no formal report on decreased or absent blood flow on colour Doppler sonography in the case of incarcerated inguinal hernia. Both conditions share the same clinical features from the initial presentation to sonography. Our patient presented with omental adhesion in the inguinal region and swelling of the vas deferens, which mimicked omental incarceration on a CT scan due to contrast enhancement. Therefore, we performed diagnostic laparoscopy and only then could we formulate the correct diagnosis and treat the patient with appropriate antibiotics.

The present article purports to share the case of a patient with vasitis and atypical imaging findings on CT that did not help clarify the diagnosis.

CT: Computed tomography; Beta-HCG: Beta-human chorionic gonadotropin; CRP: C-reactive protein; AFP: Alpha-fetoprotein.

#### Acknowledgements

Not applicable.

# Authors' contributions

Yi Hong Li was responsible for the conception and design of the work as well as data analysis and interpretation. Zhon min Huang, Ji kuen Yu and Yi Sheng Lin were supervisors and participated in the care of the patient. Yi Hong Li drafted the article. Chao Yu Hsu and Min Che Tung reviewed the article and approved the final manuscript. The author(s) read and approved the final manuscript.

# Funding

The authors received no financial support for the research, authorship, and/or publication of this article.

# Availability of data and materials

The data that support the findings of this study are available on request from the corresponding author. The data are not publicly available due to containing information that could compromise the privacy of research participants.

# Declarations

## Ethics approval consent to participate

Ethical approval is not required for this study in accordance with local guidelines. At our institution, institutional review board approval is not required for a case report.

#### Consent for publication

Written informed consent was obtained from the patient for publication of this case report and any accompanying images.

#### **Competing interests**

The authors declare that they have no competing interests.

#### Author details

<sup>1</sup>Division of Urology, Department of Surgery, Tungs' Taichung MetroHarbor Hospital, No.699, Section 8, Taiwan Boulevard, Wuqi District, Taichung City 43503, Taiwan. <sup>2</sup>Division of general surgery, Department of Surgery, Tungs' Taichung MetroHarbor Hospital, Taichung 43503, Taiwan.

Received: 14 May 2022 Accepted: 24 July 2022 Published online: 11 October 2022

#### References

- Benjamin JA, Robertson TD, Cheetham JG. Vasitis nodosa: a new clinical entity simulating tuberculosis of the vas deferens. J Urol. 1943;49:575–82. https://doi.org/10.1016/S0022-5347(17)70586-1.
- Sultan A, Hassan M, Choudhry MS, Shahani B, Ali M. Vasitis nodosa: A rare diagnosis for inguinal swelling. Cureus. 2021;13:e13759. https://doi.org/ 10.7759/cureus.13759.
- Kerkeni W, Saadi A, Ben Miled A, Chakroun M, Ayed H, Bouzouita A, et al. Vasitis: an uncommon diagnosis mimicking incarcerated inguinal hernia. Urol. 2016;93:e1. https://doi.org/10.1016/j.urology.2016.03.011.
- Matthews SJ, Tyson M, Lauti M, Zargar K. Sexually transmitted infective vasitis mimicking left inguinal hernia: computed tomography clarifies diagnosis. ANZ J Surg. 2020;90:2583–4. https://doi.org/10.1111/ans. 15957.
- Jones A, Vazirian-Zadeh M, Phan YC, Mahmalji W. Post vasectomy chronic pain: are we under diagnosing vasitis? A case report and review of the literature. Aging Male. 2020;23:437–9. https://doi.org/10.1080/13685538. 2018.1513481.
- Clavijo RI, Rose-Nussbaumer J, Turek PJ. Clinically symptomatic vasitis: clinical correlations in a rare condition. Syst Biol Reprod Med. 2010;56:445–9. https://doi.org/10.3109/19396368.2010.519814.

- Dylewski J, Sygal V. Infectious vasitis caused by chlamydia trachomatis. Infect Dis Clin Pract. 2014;22:e16–7. https://doi.org/10.1097/IPC.0b013 e31828afee1.
- Patel K, Lamb B, Pathak S, Peters J. Vasitis: the need for imaging and clinical acumen. BMJ Case Rep. 2014;2014. https://doi.org/10.1136/ bcr-2014-206994.
- Yang DM, Kim HC, Lee HL, Lim JW, Kim GY. Sonographic findings of acute vasitis. J Ultrasound Med. 2010;29:1711–5. https://doi.org/10.7863/jum. 2010.29.12.1711.
- Sommers D, Winter T. Ultrasonography evaluation of scrotal masses. Radiol Clin N Am. 2014;52:1265–81. https://doi.org/10.1016/j.rcl.2014.07. 014.
- Freeman S, Bertolotto M, Richenberg J, Belfield J, Dogra V, Huang DY, et al. Ultrasound evaluation of varicoceles: guidelines and recommendations of the European Society of Urogenital Radiology Scrotal and Penile Imaging Working Group (ESUR-SPIWG) for detection, classification, and grading. Eur Radiol. 2020;30:11–25. https://doi.org/10.1007/ s00330-019-06280-y.
- Rafailidis V, Huang DY, Sidhu PS. Paratesticular lesions: aetiology and appearances on ultrasound. Andrology. 2021;9:1383–94. https://doi.org/ 10.1111/andr.13021.
- Rebik K, Wagner JM, Middleton W. Scrotal ultrasound. Radiol Clin N Am. 2019;57:635–48. https://doi.org/10.1016/j.rcl.2019.01.007.
- Lin C, Huang TY. Vasitis: a clinical confusion diagnosis with inguinal hernia. Int Braz J Urol. 2019;45:637–8. https://doi.org/10.1590/S1677-5538. IBJU.2018.0457.
- Eddy K, Piercy GB, Eddy R. Vasitis: clinical and ultrasound confusion with inguinal hernia clarified by computed tomography. Can Urol Assoc J. 2011;5:E74–6. https://doi.org/10.5489/cuaj.10116.
- Chen CW, Lee CH, Huang TY, Wang YM. Vasitis: a rare diagnosis mimicking inguinal hernia: a case report. BMC Urol. 2019;19:27. https://doi.org/10. 1186/s12894-019-0460-x.
- Calderon Miranda WG, Moscote-Salazar LR, Parizel PM. Vasitis from laparoscopic inguinal hernia repair. J Belg Soc Radiol. 2018;102:34. https://doi. org/10.5334/jbsr.1523.
- Gupta AK, Vazquez OA, El Haddi J, Dedwylder M, Yeguez JF. Amyand's hernia: perforated appendix in an incarcerated inguinal hernia. Cureus. 2020;12:e7622. https://doi.org/10.7759/cureus.7622.
- Roopkamal Sidhu AD, Shah H, Chudasama N. Mesenteric volvulus in conjunction with an inguinal hernia in a female [internet]; 2014. https:// www.eurorad.org/case/11830
- Sutton E, Emuakhagbon V, Jones VM, McMasters K. Spontaneous mesenteric hematoma associated with recurrent incarcerated inguinal hernia. Am Surg. 2015;81:E3–5.
- Lokavarapu MJ, Huda F, Mahindrakar B Jr, Kumar S, Kumar N. Giant mesenteric cyst with gastric perforation masquerading as obstructed inguinal hernia: a rarest of the rare case. Cureus. 2021;13:e17919. https:// doi.org/10.7759/cureus.17919.

# **Publisher's Note**

Springer Nature remains neutral with regard to jurisdictional claims in published maps and institutional affiliations.

# Ready to submit your research? Choose BMC and benefit from:

- fast, convenient online submission
- thorough peer review by experienced researchers in your field
- rapid publication on acceptance
- support for research data, including large and complex data types
- gold Open Access which fosters wider collaboration and increased citations
- maximum visibility for your research: over 100M website views per year

# At BMC, research is always in progress.

Learn more biomedcentral.com/submissions

